CT ANGIOGRAPHY OF THE ABDOMEN

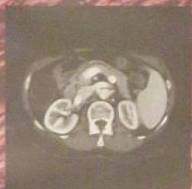

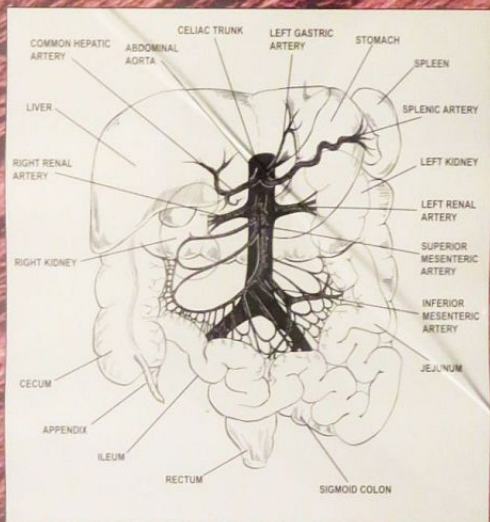

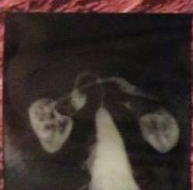

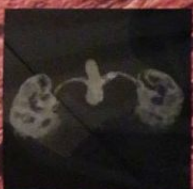

THE ART OF ANATOMY



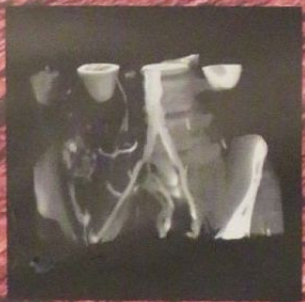

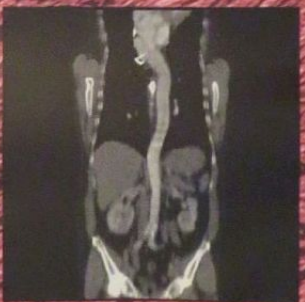

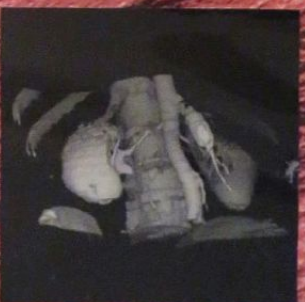

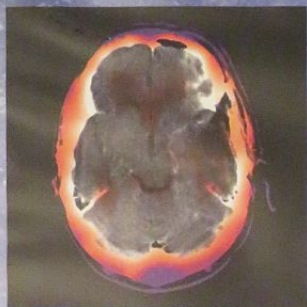

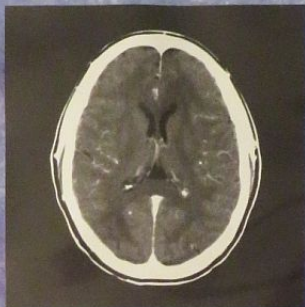

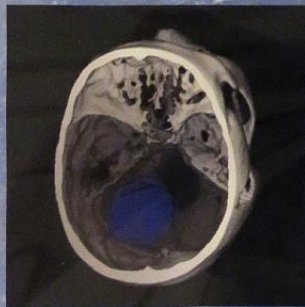

CT IMAGING OF THE BRAIN



 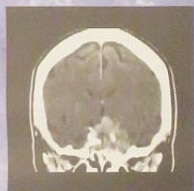 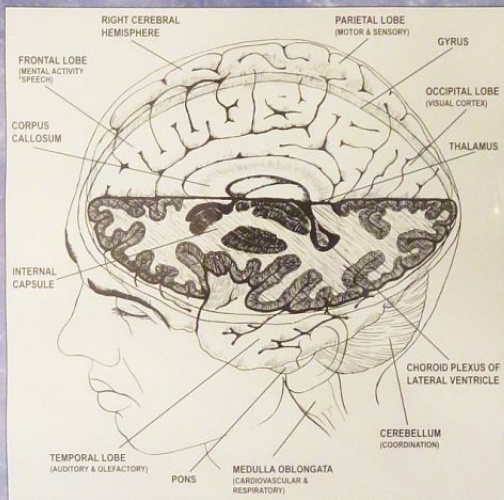 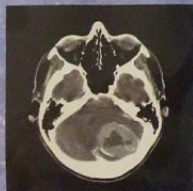 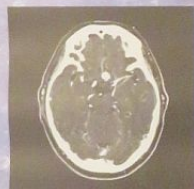 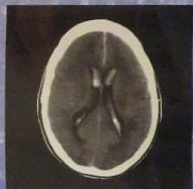 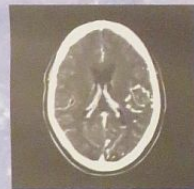 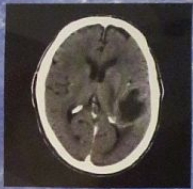 **PICKER** CT DIVISION

THE ART OF ANATOMY

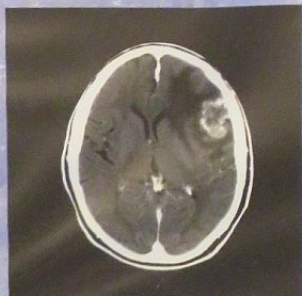

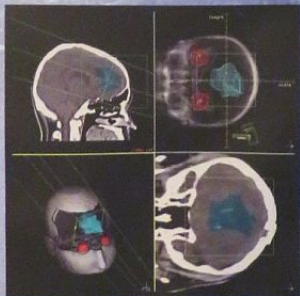

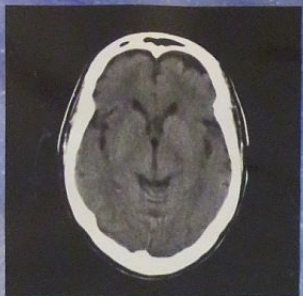

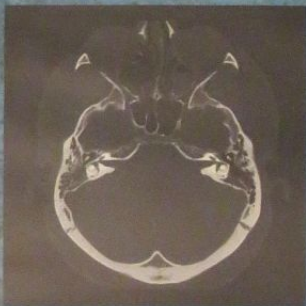

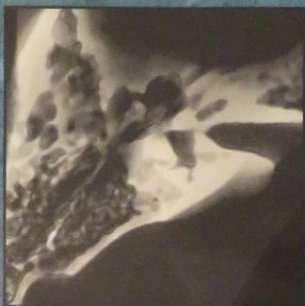

SPIRAL CT OF THE INNER EAR

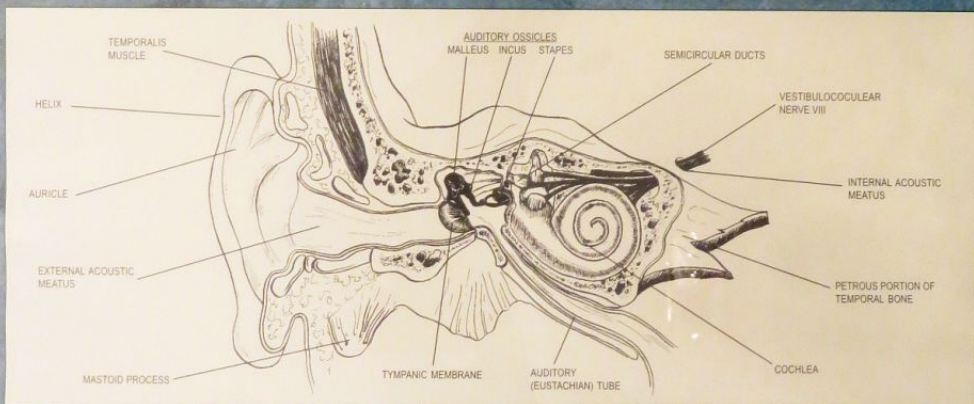

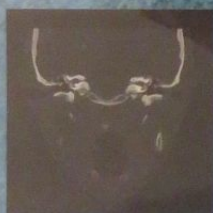

THE ART OF ANATOMY





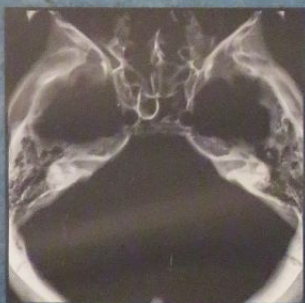

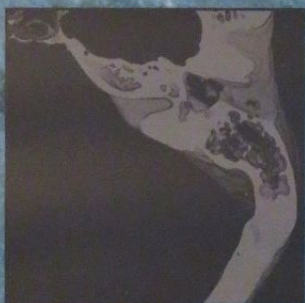

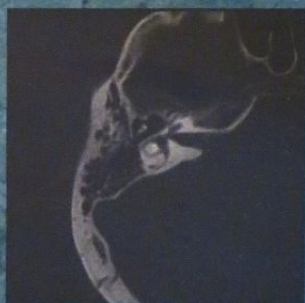

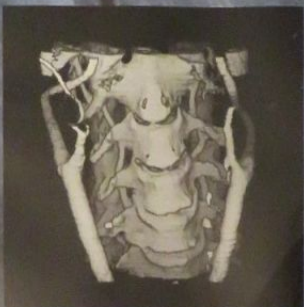

CT ANGIOGRAPHY OF THE NECK



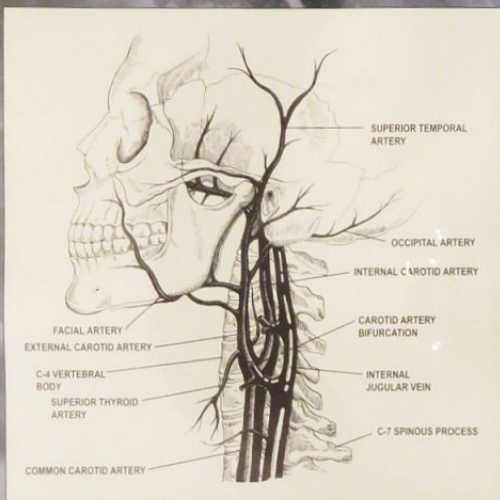

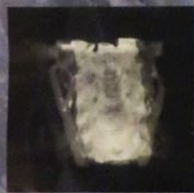

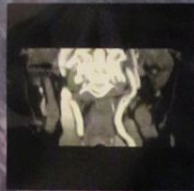

PICKER CT DIVISION

THE ART OF ANATOMY

